Bones III-Hand and Foot

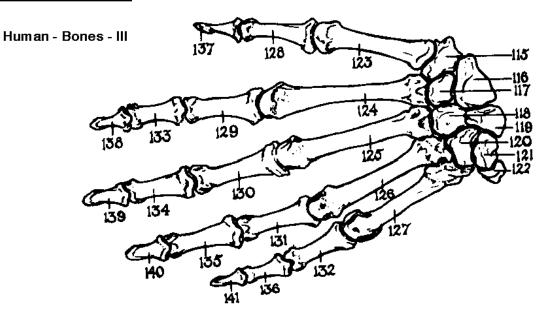

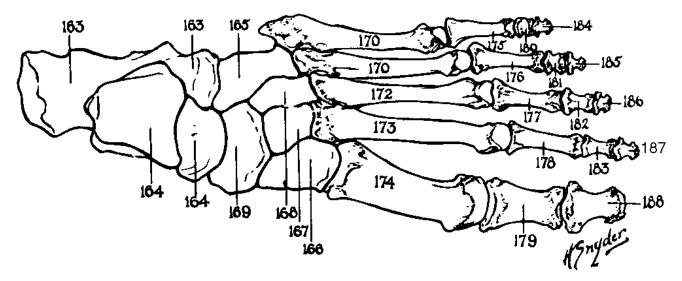

Carpal bones of the left wrist 115. Greater multangular 116. Navicular 117. Lesser multangular 118. Capitate 119. Lunate 120. Hamate 121. Triangular

122. Pisiform

123-127. Metacarpus 128-132. Phalanges 1st row 133-136. Phalanges 2nd row 137-141. Phalanges 3rd row or digits Tarsal bones of the left ankle 163. Calcaneus 164. Talus or astragalus 165. Cuboid 166. 1st cuneiform 167. 2nd cuneiform 168. 3rd cuneiform 169. Navicular

170-174. Metatarsus 175-179. Phalanges 1st row 180-183. Phalanges 2nd row 184-188. Phalanges 3rd row or digits

Ward's Human Anatomy Clip Art © 1991 WARD'S Natural Science Establishment, Inc. All rights reserved.

MAC-human03

Bones IV-Clavicle, Scapula, Arm and Leg

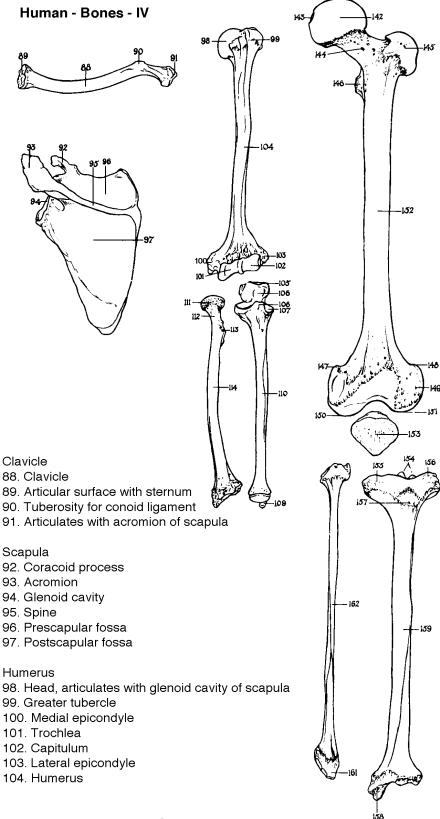

105. Olecranon 106. Semilunar notch 107. Radial notch 108. Coronoid process 109. Styloid process 110. Ulna Radius 111. Head of radius 112. Neck 113. Radial tuberosity 114. Radius Femur 142. Head 143. Fovea capitis femoris 144. Neck 145. Greater trochanter 146. Lesser trochanter 147. Adductor tubercle 148. Lateral epicondyle 149. Lateral epicondyle 150. Medial condyle 151. Lateral condyle 152. Femur 153. Patella Tibia 154. Intercondyloid eminence 155. Medial condyle 156. Lateral condyle 157. Tuberosity 158. Medial malleolus 159. Tibia Fibula 160. Styloid process 161. Lateral malleolus 162. Fibula

Ulna