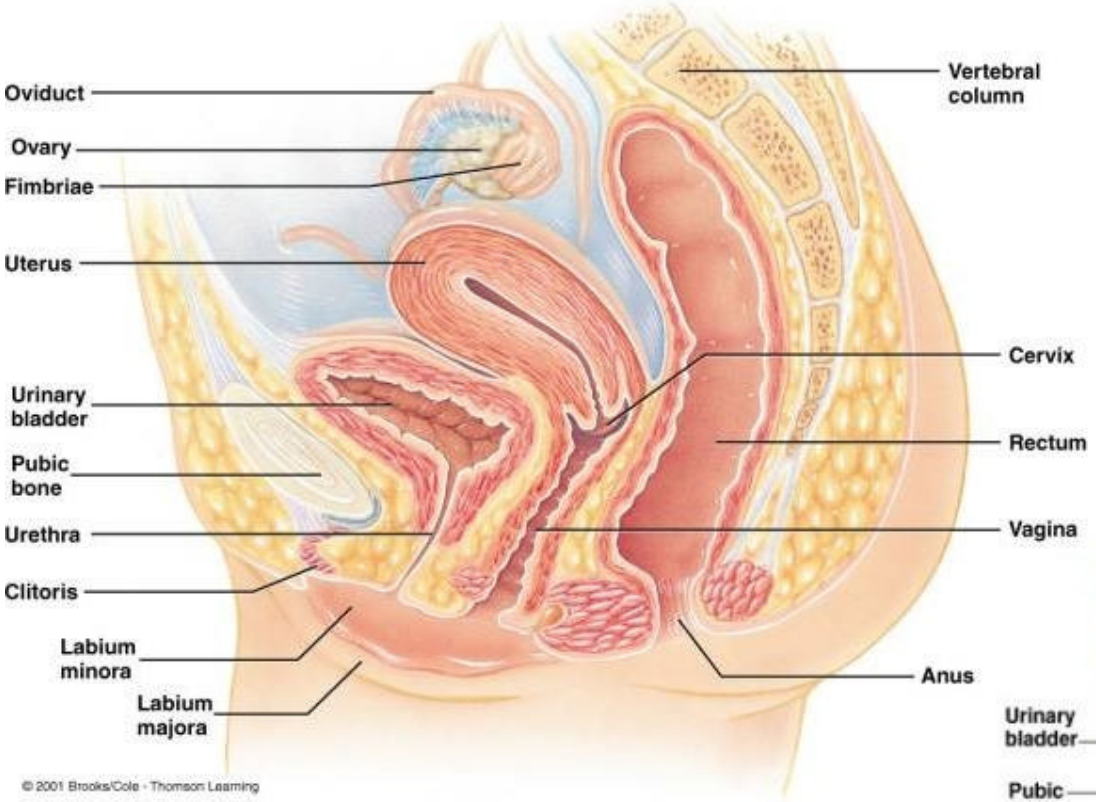
Oviduct
Ovary
Fimbriae
Uterus
Urinary bladder
Pubic bone
Urethra
Clitoris
Labium minora
Labium majora
Vertebral column
Cervix
Rectum
Vagina
Anus
© 2001 Brooks/Cole - Thomson Learning

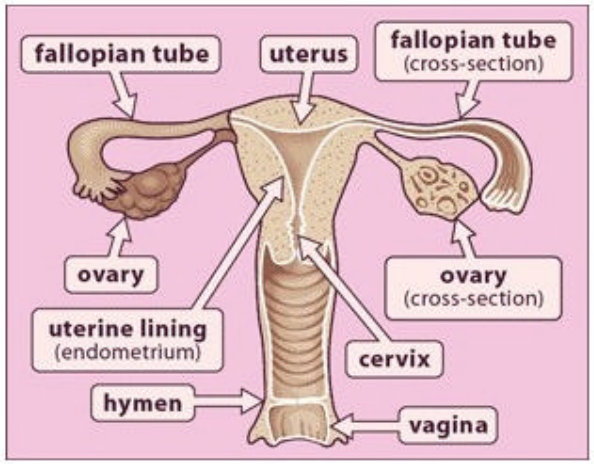
fallopian tube
uterus
fallopian tube (cross-section)
ovary
ovary (cross-section)
uterine lining (endometrium)
cervix
hymen
vagina

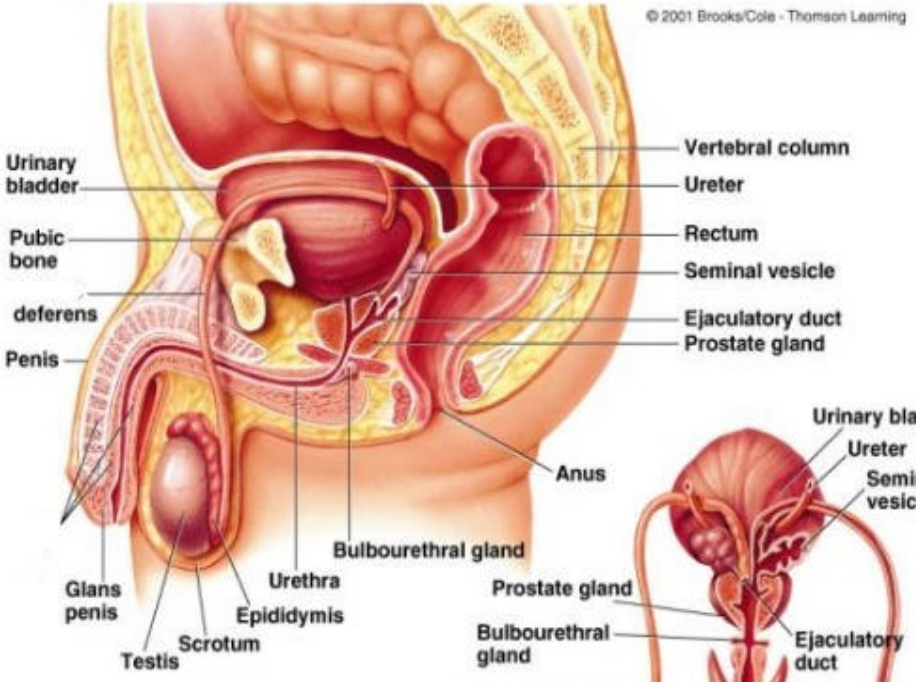
© 2001 Brooks/Cole - Thomson Learning
Urinary bladder
Pubic bone
deferens
Penis
Vertebral column
Ureter
Rectum
Seminal vesicle
Ejaculatory duct
Prostate gland
Anus
Bulbourethral gland
Urethra
Glans penis
Epididymis
Scrotum
Testis

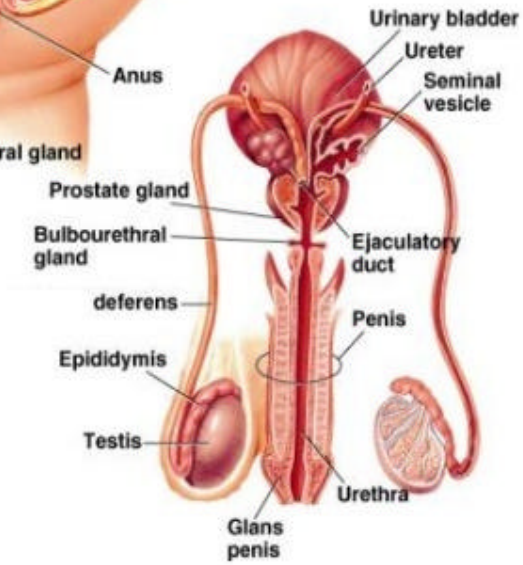
Urinary bladder
Ureter
Seminal vesicle
Prostate gland
Bulbourethral gland
Ejaculatory duct
deferens
Penis
Epididymis
Testis
Urethra
Glans penis